

CyclinD1 Positive High-Grade Endometrial Stromal Sarcoma: A Fascinating Entity!

Divya Shelly*, Imtiaz Ahmed, Sampath K. Srinivasagowda and Reena Bharadwaj

Department of Pathology Armed Forces Medical College, Pune. India

ABSTRACT

The 2014 WHO classifies endometrial stromal tumours into endometrial stromal nodule (ESN), low-grade endometrial stromal sarcoma (LGESS), high-grade endometrial stromal sarcoma (HGESS), and undifferentiated uterine sarcoma (UUS). LGESS and HGESS are histomorphologically, immunohistochemically and genetically distinct from each other.

A 51-year-old postmenopausal lady presented to us with vaginal bleeding. Radiological findings revealed a well defined heterogeneous lesion involving the whole of uterus. Hysterectomy revealed a large polypoidal tumour, occupying the entire uterine cavity. Microscopically, the tumor was predominantly composed of epithelioid cells with very few intervening spindle cell areas. Immunohistochemically, epithelioid cells were diffusely positive for cyclinD1, while were negative for CD10, ER, PR. Diagnosis of cyclinD1 positive HGESS was rendered. This case highlights the importance of performing cyclinD1 immunostaining in diagnosing HGESS.

Keywords: CyclinD1, Endometrial Stromal Sarcoma, High-grade

Introduction

Endometrial stromal tumours (EST) of the uterus are uncommon tumours, which account for less than 2% of all uterine tumours. The 2014 WHO classifies these tumours into endometrial stromal nodule (ESN), lowgrade endometrial stromal sarcoma (LGESS), highgrade endometrial stromal sarcoma (HGESS), and undifferentiated uterine sarcoma (UUS).^[1-3] Out of all these entities, HGESS is unique and has gone through several modifications since the earliest study by Norris and Taylor. ^[4] This entity was removed from WHO 2003 classification, however, with progress in molecular understanding of ESSs, and identification of YWHAE-NUTM2A/B (previously known as YWHAE-FAM22A/B) gene fusion, HGESS has again been reintroduced in the updated 2014 WHO classification of uterine mesenchymal tumours. LGESS and HGESS are not only histomorphologically and genetically distinct but also express different immunomarkers. While LGESS usually expresses strong CD10, ER, PR; HGESS is typically negative for CD10, ER, PR.^[3] Although molecular confirmation (RT-PCR or FISH analysis) currently represents the standard to establish a definitive diagnosis of YWHAE- NUTM2A/B ESS, these tests are presently offered only at a few centers. Nevertheless, it is necessary to identify HGESS, as these patients may not respond to anti-estrogenic therapy unlike LGESS and the prognosis of YWHAE-rearranged cases is intermediate between LGESS and UUS. [3] Lee et al has demonstrated consistent upregulation cyclinD1 in YWHAE-NUTM2 ESS. [5] Their study also revealed that YWHAE- rearranged cases show diffuse (\geq 70%) moderate to strong immunostaining for cyclinD1 in tumour cells. Thus they deducted that cyclin D1 can be used as a surrogate marker for identification of *YWHAE-NUTM2* ESS in appropriate setting.^[5] Here we present a case of HGESS, which was diagnosed based upon diffuse cyclinD1 positivity.

Case Report

A 51-year-old postmenopausal lady presented to us with history of off and on vaginal bleeding of 01 year duration. Per abdominal findings were a 12 weeks size mass which was firm, tender with smooth well defined borders.

Radiological Findings: She underwent transabdominal ultrasonography that revealed a bulky uterus measuring $11.5 \times 10 \times 3$ cm and showing heregenous echotexure. Right ovary was also bulky. She also underwent MRI pelvis which disclosed a well defined heterogeneous lesion involving the whole of uterus and measuring $8.3 \times 5.9 \times 7.5$ cm. The lesion was predominantly soft with cystic areas. The lesion was extending upto uterocervical junction. Fat planes between the mass and urinary bladder were illdefined. The right adnexal mass measured 5.6×5.2 cm.

She underwent transabdominal hysterectomy with bilateral salpingoophrectomy. During intraoperative examination, a large uterine mass of the size of 12 weeks was noted, with extra uterine extension to right adnexa. The mass was adherent to the bladder and rectum. The mass could not be removed in toto.

Pathological Findings: Grossly, the hysterectomy specimen revealed an enlarged uterus measuring $11.5 \times 10 \times 3.5$

cm. On cutting open, entire uterine cavity was occupied by a large polypoid mass measuring 9x6 cm. The tumour seemed to be involving entire myometrium and overlying serosa. (Figure 1a) The enometrium varied in thickness from 0.1 to 0.2 cm. Cut surface of the tumour was soft and fleshy with few areas of hemorrahge and necrosis. Few areas showing cyst formation were also noted. Tumour grossly involved right parametrium and right adnexa.

Multiple sections from the tumour revealed predominantely large areas of monomorphic proliferation of epithelioid cells in vague nested pattern seperated by delicate curvilinear vasculature. (Figure 1b) Few areas of spindle cell component with fibromyxoid stroma were also noted. (Figure 1c) The epithelioid cells showed moderate amount of eosinophilic cytoplasm with irregular nuclear contour, fine evenly dispersed chromatin with nuclear clearing and lack of prominent nucleoli. (Figure 1d) Mitotic count was 10-12/10 HPF. Areas of necrosis were seen. Extensive sampling (total 15 sections from tumour) did not reveal any carcinomatous component.

On Immunohistochemistry, epithelioid tumor cells were negative for CD10, broad-spectrum CK, EMA, desmin, smooth muscle actin (SMA), caldesmon, ER, PR, LCA, CD43, inhibin, CD99, WT-1, HMB-45, c-Kit/ CD117, DOG1, and p53. Epithelioid tumor cells exhibited diffuse nuclear staining for cyclinD1, which was negative in areas of spindle cell component (Figures 2a-d). However, spindle cell component exhibited positive staining for CD10.

Based upon histomorphology and immunohistochemistry, diagnosis of cyclinD1 positive high-grade endometrial stromal sarcoma (HGESS) was finally rendered. Post-operatively, the patient underwent 40Gy/28# of radiotherapy. She is presently doing well and is under follow-up.

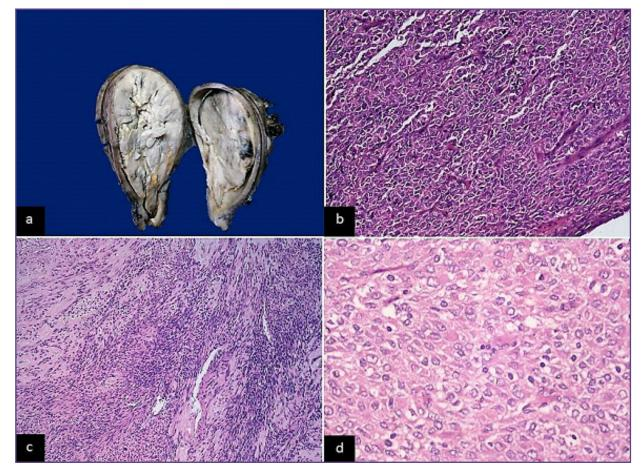

Fig. 1: Endometrial stromal sarcoma, high grade. (a) Gross examination revealed a large polypoidal mass occupying the entire uterine cavity. (b) Infiltrating tumor composed of predominately nested growth of epithelioid cells separated by thin vascular channels. H and E, $\times 200$. (c) Few areas of spindle cell growth with fibromyxoid stroma were also seen. H and E, $\times 200$. (d) The epithelioid cells showed moderate amount of eosinophilic cytoplasm with irregular nuclear contour, fine evenly dispersed chromatin with nuclear clearing and lack of prominent nucleoli. H and E, $\times 400$.

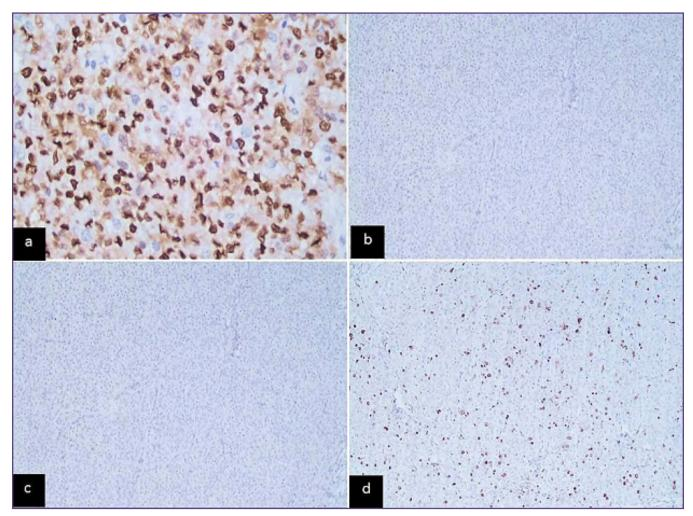

Fig. 2: Immunohistochemistry results of epithelioid component. (a) Epithelioid tumour cells showed strong and diffuse positivity for cyclinD1. Diaminobenzidine (DAB), ×200. (b) CD10 negativity in epithelioid cells. DAB, ×200. (c) ER negativity in epithelioid cells. DAB, ×200. (d) MIb-1 labelling index was 20-25%. Diaminobenzidine (DAB), ×200.

Discussion

Endometrial stromal sarcomas accounts for approximately 0.2% of all malignant uterine tumors and 10–15% of uterine sarcomas. These tumours frequently occur in women between 40 and 55 years of age, as seen in the present case.^[6]

Norris and Taylor, in 1966 first classified EST into ESN, LGESS, and HGESS.^[4] The subdivision into low-grade (<10 mitosis/10HPF) and high-grade(\geq 10 mitosis/10 HPF) was based on mitotic count. They studied necrosis and cytological atypia but found these to be prognostically not relevant. However, further studies confirmed that even mitotic count was not prognostically significant. Consequent to this, the 2003 WHO classification removed the category of high grade ESS and reclassified these tumours into 'ESS' (low-grade tumours with histological resemblance)

to proliferative endometrial stroma) and 'undifferentiated endometrial sarcoma (UES)' (pleomorphic tumours with no resemblance to endometrial stroma). Problem with the 2003 WHO classification was that not only UES was a heterogeneous category comprising of tumours with different clinical behavior but it was also silent on categorization of tumours with components of high-grade and low-grade ESS. Further molecular studies showed that ESSs was characterized by translocation involving chromosomes 7 and 17 [t(7; 17)(p15; q21)], leading to fusion of JAZF1/JJAZ1/SUZ12, however, only 50-60% of UES cases demonstrated this translocation. [6,7] Lee et al in 2012 described a novel genetic fusion between YWHAE and FMS22A/B (now NUTM2A/B) in ESS harbouring translocation involving chromosome 10 and 17 [t(10;17) (q22;p13)] and associated clinicopathological features. ^[8] Of the 11 YWHAE-rearranged primary uterine tumors described by them, 7 contained a mixture of round cell and spindle cell areas, whereas 3 and 1 showed a purely round cell and purely spindle cell appearance, respectively. The round cell component described was highly cellular, and the tumor cells were typically arranged in a vaguely nested growth pattern, with the nests being separated by a delicate stromal capillary network. The round cells were epithelioid in appearance with scant to moderate amount of eosinophilic cytoplasm, had irregular nuclear contours with inconspicuous nucleoli. These tumours showed brisk mitosis and areas of necrosis. Our case also demonstrated high - grade round cell component with characteristic nuclear features, brisk mitosis and areas of necrosis.

Immunohistochemically, the high-grade round cell component of the tumour shows diffuse strong nuclear staining for cyclinD1, lack of CD10, and weak or absent staining for ER and PR. ^[6] This is in contrast to LGESS which characteristically show diffuse CD10, ER, PR positivity and weak/patchy cyclinD1 staining. Our case also showed strong nuclear staining for cyclinD1 in more than 70% of epithelioid tumour cells and negative staining for ER, PR, and CD10. Spindle cell component showed CD10 positivity and cyclin D1 negativity.

YWHAE-NUTM2A/B (previously *YWHAE- FMS22A/B*) rearrangement needs to be confirmed by molecular tests such as reverse transcription polymerase chain reaction (RT-PCR) or fluorescence in situ hybridization (FISH) analysis. However, in limited resource settings, these tests may not be available at all the centers. In this scenario, the distinctive morphological and immunohistochemical features of HGESS are generally good surrogate markers for *YWHAE-* rearrangement. In fact, Lee et al observed diffuse cyclinD1 positivity in YWHAE-rearranged ESS cases with sensitivity of 100% and specificity of 99%. ^[5] Genetic analysis could not be performed in our case due to non-availability of the test in our laboratory.

Differential diagnosis in our case included epithelioid leiomyosarcoma, malignant perivascular epithelioid cell tumour (PEComa), undifferentiated uterine sarcoma, and undifferentiated uterine carcinoma. No conventional areas of leiomyosarcoma were seen and tumour cells were negative for SMA, desmin, and caldesmon. PEComa was excluded by absence of immunoexpression of muscle and melanocytic markers. Undifferentiated uterine carcinoma (UUC) can occur in pure form or in combination with low-grade endometrioid adenocarcinoma and show diffuse positivity for cyclinD1. However, they usually show focal/ patchy positivity for EMA/ broad-spectrum CK. In our case, no areas of low-grade endometrioid adenocarcinoma were identified despite of extensive sampling (total 15 sections studied of tumour). The tumour cells showed no immunostaining with EMA/ CK. Adequate tumour sampling is of paramount importance in the cases where UUC and HGESS are in differential diagnosis. This fact was highlighted by Shah et al, in their study of cyclinD1 expression in ten cases of UUC.^[10] All the tumours showed cyclinD1 expression, with six cases showing diffuse and strong staining and four cases with patchy staining. Thus, adequate sampling and staining for EMA/broad-spectrum CK cannot be overemphasized to rule out any carcinomatous component.

UUS is a high-grade sarcoma that lacks a specific line of differentiation. Histologically, these have been classified into uniform (UUS-u) and pleomorphic (UUS-p) type. ^[9] Out of these, UUS-u can show morphological and immunohistochemical overlap with HGESS. However, finding of CD10 positivity in UUS-u usually excludes HGESS. ^[4]

It is important to diagnose HGESS, because these patients usually present with advanced stage disease (stages II–IV) and frequently have recurrences, usually within a few years after initial surgery. Anti-estrogenic therapy is likely ineffective given the lack of ER and PR immunopositivity in the high-grade component. Furthermore, although experience is limited, adjuvant therapy may provide survival benefit. ^[3]

Conclusion

In high grade uterine mesenchymal tumours showing round cell component in isolation or with spindle cell component, revealing absent CD10 immunoexpression, an extended panel of immunohistochemistry, including cyclinD1 should be added, before labelling the tumour as undifferentiated uterine sarcoma. This has prognostic as well as therapeutic implications.

References

- Conklin CM, Longacre TA. Endometrial stromal tumors: the new WHO classification. Adv Anat Pathol 2014;21:383– 393.
- Lee CH, Nucci MR. Endometrial stromal sarcoma-the new genetic paradigm. Histopathology 2015;67:1–19.
- Ali RH, Rouzbahman M. Endometrial stromal tumours revisited: an update based on the 2014 WHO classification. J Clin Pathol 2015;68:325–332.
- Norris HJ, Taylor HB. Mesenchymal tumors of the uterus. I. A clinical and pathological study of 53 endometrial stromal tumors. Cancer 1966;19:755–66.

- Lee CH, Ali RH, Rouzbahman M, et al. Cyclin D1 as a diagnostic immunomarker for endometrial stromal sarcoma with YWHAE-FAM22 rearrangement. Am J Surg Pathol 2012;36:1562–70.
- Marisa R Nucci. Practical issues related to uterine pathology: endometrial stromal tumors Modern Pathology (2016) 29, S92–S103.
- Koontz JI, Soreng AL, Nucci M, Koontz JI, Soreng AL, Nucci M, et al. Frequent fusion of the JAZF1 and JJAZ1 genes in endometrial stromal tumors. Proc Natl Acad Sci U S A 2001;98:6348-53.
- Lee CH, Marino-Enriquez A, Ou W, et al. The clinicopathologic features of YWHAE-FAM22 endometrial stromal sarcomas: a histologically high-grade and clinically aggressive tumor. Am J Surg Pathol 2012;36:641–53.
- Kurihara S, Oda Y, Ohishi Y et al. Endometrial stromal sarcomas and related high- grade sarcomas: immunohistochemical and molecular genetic study of 31 cases. Am J Surg Pathol 2008;32:1228–1238.
- 10. Cyclin D1 does not distinguish YWHAE-NUTM2 highgrade endometrial stromal sarcoma from undifferentiated endometrial carcinoma. Am J Surg Pathol 2015;39(5):722-724.

*Corresponding author: Divya Shelly, Assistant Professor, Department of Pathology, Armed Forces Medical College, Sholapur Road Pune-411040 India Phone: +91 9930676695 Email: dshelly13@gmail.com

> Date of Submission : 29.05.2017 Date of Acceptance : 09.07.2017 Date of Publication : 26.10.2017

Financial or other Competing Interests: None.

Annals of Pathology and Laboratory Medicine, Vol. 4, Issue 5, September-October, 2017