

# Hepatic Expression of Nitric Oxide Isoforms and Serum Nitrites/ Nitrates in Chronic Hepatitis C With or Without Schistosomiasis

# Afkar Abdel-Ghany Badawy<sup>1</sup>, Olfat Hammam<sup>1</sup>, Mona Moussa<sup>1</sup>, Raafat Atta<sup>2</sup>, Tarek Aboshousha<sup>1</sup>, Noha Said Helal<sup>1</sup>\*, Nihal El-Assaly<sup>3</sup> and Nawal El-Badrawy<sup>2</sup>

<sup>1</sup>Department of Pathology, Theodor Bilharz Research Institute, Giza, Egypt. <sup>2</sup>Department of Gastroenterology & Hepatology, Theodor Bilharz Research Institute, Giza, Egypt. <sup>3</sup>Department of Clinical Chemistry, Theodor Bilharz Research Institute, Giza, Egypt.

*Keywords:* Inducible nitric oxide synthase, Endothelial nitric oxide synthase, Chronic hepatitis C, Schistosomiasis, Immunohistochemistry.

# ABSTRACT

**Background:** Role of nitric oxide (NO) in pathogenesis of chronic viral hepatitis is not fully understood but it seems that its overproduction is responsible for the pathological changes under inflammatory conditions.

**Methods:** This study was undertaken to evaluate hepatic expression of inducible NO synthase (iNOS) and endothelial NO synthase (eNOS) as well as assessment of serum nitrates/nitrites representative to NO release in Egyptian chronic hepatitis C (CHC) with or without schistosomiasis and their relation to histopathology in 72 core liver biopsies from CHC patients. Hepatic sections were immunohistochemically stained by antibodies of iNOS and eNOS.

**Results:** In control livers, iNOS was detected in hepatocytes and localized mainly in periportal zone of liver acinus, while eNOS was uniformly distributed in hepatocytes as well as in sinusoidal and vascular endothelium. In diseased livers, both isoforms overexpressed in a diffuse distribution pattern, eNOS translocated to hepatocytic nuclei, and iNOS consistently labeled portal tract inflammatory cells. Over expression of iNOS and serum level of NO correlated with hepatitis activity and fibrosis, while that of eNOS correlated with Schistosomal coinfection.

**Conclusions:** Chronic hepatitis C is accompanied by significant iNOS up-regulated expression and increased serum level of NO that reflects disease severity. Schistosomal coinfection can be considered as a risk factor for haemodynamic disturbance. Further studies are required to determine whether iNOS inhibitors could be useful in reducing liver disease severity and improve the benefits of antiviral therapies.

\*Corresponding author: Noha Said Helal, Pathology Department, Theodor Bilharz Research Institute, El-Nile Street, Warrak El-Hadar, Imbaba, PO Box 30, Giza 12411, Egypt. Phone: +20 235401019 Email: nohasaidhelal@yahoo.com

# Introduction

World Health Organization (WHO), 2015<sup>[1]</sup>reported that 130-150 million people globally have chronic hepatitis C infection and approximately 500 000 people die each year from hepatitis C-related diseases.Egypt has the highest prevalence of hepatitis C virus (HCV) in the world, estimated nationally at 14.7%,<sup>[2]</sup>especially genotype 4a.<sup>[3]</sup>

Schistosomiasis is a parasitic disease caused by blood flukes (Trematodes) of the genus Schistosoma.<sup>[4]</sup>According to WHO, 2012<sup>[5]</sup>,the disease affects at least 240 million of people in the world. In Egypt viral hepatitis along with Schistosoma mansoni infection is the major cause of chronic liver disease and liver cirrhosis.<sup>[6]</sup>

Hepatic inflammation, steatosis and fibrosis are either direct consequences of hepatitis B and C virus infection or indirect damage determined by the subsequent inflammation and oxidative stress.<sup>[7]</sup>An important mediator of chronic inflammatory processes in liver cells could be the nitric oxide(NO).<sup>[8]</sup>This free radical is produced from L-arginin during the conversion of citrulin in a reaction catalyzed by nitric oxide synthase (NOS).<sup>[9]</sup>NO is produced by 2 constitutive isoforms of the enzyme NOS (endothelial or type 3 NOS/eNOS and neuronal or type 1NOS/nNOS) and 1 inducible isoform (iNOS or type 2NOS).<sup>[10]</sup>

The results of reports investigating NOS isoforms in hepatic tissue are somewhat controversial.<sup>[11]</sup>In healthy livers, iNOS is not thought to be expressed constitutively. However, it is readily up-regulated in the liver under a number of disease conditions, including ischemia-reperfusion injury, hepatic fibrosis, cirrhosis and regeneration.iNOS is also up-regulated *in vitro* in hepatocytes and Kupffer cells in response to endotoxins and cytokines alone or in combination.<sup>[12]</sup>The availability of specific antibodies directed against iNOS has prompted attempts to understand their cellular distribution in the liver, and how that may affect the pathogenesis of liver dysfunction.<sup>[12]</sup>

In normal liver, small quantities of NO are generated by eNOS in order to maintain perfusion in liver sinusoids by influencing vascular tonus or permeability. NO could also regulate leukocytes adhesion to liver sinusoids endothelium and inhibits platelets adhesion and aggregation.<sup>[13]</sup>

Nitric oxide is considered to exert a hepato-protective action against tissue injury and cytotoxic effects of invading microorganisms, parasites and tumor cells.<sup>114, 15</sup>Nitric oxide is involved in the control of programmed cell death. Its effects on apoptosis depend on its concentration in one hand and the cell types in the other. Low concentrations block apoptosis via inhibition of the main mediators of cell death-caspases (caspase-3 and -8),

while higher concentrations are toxic via the formation of reactive products like peroxynitrite and dinitrogen trioxide.<sup>[16]</sup>However any situation that causes uncontrolled, prolonged and/or massive production of NO by iNOS may result in liver damage; leading to inflammation and even tumor development.<sup>[17]</sup>Nitric oxide plays an active role in the progression of liver fibrosis and hepatocellular damage in chronic viral hepatitis.<sup>[18, 19]</sup>

In cirrhosis, the primary factor leading to portal hypertension is an increase in intra-hepatic resistance to blood flow. Many vasoactive substances contribute to the development of portal hypertension. Among these, nitric oxide is the key mediator that paradoxically regulates the sinusoidal (intrahepatic) and systemic/splanchnic circulation.<sup>[20]</sup> NO is considered a powerful endogenous vasodilator,<sup>[21]</sup> and the NOS isoform involved in this seems to be mainly eNOS.<sup>[22]</sup>

The intracellular NO quickly forms nitrate and nitrites which are the stable end product that can be estimated in plasma, urine, and other body fluids as ascitic fluid.<sup>[23]</sup>

This study aims to reveal the role of NO in pathogenesis of chronic liver diseases through demonstration of hepatic immunoexpression of iNOS and eNOS in Egyptian CHC with or without schistosomiasisas well as estimation of circulating NO in these disease entities.

# **Material and Methods**

#### **Patients and Controls**

This study was conducted on 72 patients with chronic liver disease admitted to Department of Gastroenterology and Hepatology, Theodor Bilharz Research Institute (TBRI), Giza, Egypt.Patients were subjected to thorough clinical examination and abdominal ultrasound (Hitachi EuB-515A).Core liver biopsies were obtained from patients by percutaneous ultrasound-guided Menghini needle for histopathological and immunohistochemical studies.

#### Serological Investigations

- 1. Liver Function Tests: Asparate aminotransferase (AST), Alanine aminotransferase (ALT) activities, and bilirubin were determined in serum according to the method described by Reitman &Frankel.<sup>[24]</sup>
- Circulating schistosomal antigen and anti: schistosomal antibodies were done according to Demerdash et al<sup>[25]</sup>and Engvall & Perlman<sup>[26]</sup> respectively.
- 3. Hepatitis viral Markers were Detected Including: Hepatitis B surface antigen, anti-HBs antibodies, total and IgM class antibodies against hepatitis B core antigen using enzyme immunoassay kits (Murex Diagnostics, Dartford, England). Anti-HCV antibodies were detected using Version V anti-HCV ELISA kit

(Murex Diagnostics, Dartford, England). Circulating HCV-RNA was performed to confirm the presence of HCV antigenemia by nested RT-PCR using a set of primers within the 5' non-translated region according to Saber et al<sup>[27]</sup>

4. Nitric Oxide Level: Quantitative determination of nitric oxide concentration in serum was done using total NO/Nitrite/Nitrate assay (R&D systems, Inc., Code no. KGE001, Minneapolis, Minnesota, USA).

Patients were included in this study if they had: (a) Clinical and laboratory evidence of CHC (b) Circulating anti-HCV antibodies by enzyme-linked immunosorbent assay (ELISA) (c) HCV-RNA viraemia (d) Histological evidence of chronic hepatitis consistent with HCV disease.

The study also included 5 controls(needle liver biopsies taken from donors for liver transplantation). They had normal clinical, biochemical and ultrasonographic findings. Hepatitis B surface antigen and anti-HCV antibodies were negative.

The study protocol conformed to the ethical guidelines of the 1975 Declaration of Helsinki. Patients were informed and signed the study informed consent following instructions of TBRI ethical committee.

#### Histological Assessment

Liver biopsies were fixed in formalin and embedded in paraffin. The slides were stained by Hematoxylin-eosin and Masson trichrome for routine histopathological evaluation and assessment of fibrosis.Degree of CHC disease necroinflammation (activity) and stage of fibrosis were scored according to METAVIR scoring system using grade and stage system as follow:<sup>[28]</sup>

- Grade of hepatitis activity; based on amount of inflammation:
  - A0 = no activity.
  - A1 = mild activity.
  - A2 = moderate activity.
  - A3 = severe activity.
- Stage of fibrosis; representing amount of fibrosis or scarring:
  - F0 = no fibrosis.
  - F1 = portal fibrosis without septa.
  - F2 = portal fibrosis with few septa.
  - F3 = numerous septa without cirrhosis.
  - F4 = cirrhosis.

A1 included 34 cases; A2:26 cases and A3:12 cases.

F0/F1 included 44 cases; F2:14 cases; F3:8 cases and F4:6 cases.

Schistosomal granulomatous lesions and steatosis were also assessed.

#### Immunohistochemical Technique

The paraffin embedded liver biopsies were used by applying the Avidin-Biotin peroxidase complex (ABC) method. Sections were dewaxed and rehydrated. Endogenous peroxidase activity was guenched by incubation of the slides in a solution of 0.3 % hydrogen peroxide in methanol for 10 minutes. Antigen retrieval was performed to unmask the antigens by microwaving the slides in citrate buffer solution (pH 6.0) for 15 minutes at 700w. Duplicate liver sections were incubated overnight at 4°C withrabbit anti-human polyclonal antibodies for iNOS(Santa Cruz Biotechnology Inc., Catalog no. SC-65, Dallas, Texas, USA) and eNOS (NeoMarkers-Lab vision corp., Code no.RB-1711, Cheshire, UK). Both antibodies were used in the appropriate dilutions (1:50) using antibody diluent.Sections were incubated at room temperature for 10 minutes with biotinylated secondary anti-rabbit antibody (Universal detection kit, DAKO, Code no.K0673, Glostrup, Denmark). Then streptavidin horseradish peroxidase conjugate was applied on the slides for 10 minutes. The antigen was visualized by the addition of diaminobenzidine substrate solution for 10 minutes. Sections were counterstained with Mayers Hematoxylin then mounted. For each antibody tested, we performed a negativecontrol in which the primary antibody was replaced byphosphate buffer saline.

#### **Immunostaining Interpretation**

Immunstained sections were examined under light microscopy at 400X to assess type of cells expressing the studied antibodies, type of expression either nuclear or cytoplasmic as brown deposits in labeled structures, and the extent of expression by semi-quantitative evaluation of the mean percentage of positive cells in 10 consecutive microscopic fields.

#### **Statistical Analysis**

All data were analyzed by SPSS software version 18 (IBM corporation, Armonk, New York, USA) and expressed as mean  $\pm$  SD.

Comparisons were performed by using ANOVA test. Spearman correlation coefficient served to clarify the relationship between variables. A "p" value less than 0.05 was considered statistically significant.

# Results

The study included 72 patients (50 men and 22 women) with a mean age of  $38.67 \pm 8.38$  (age range from 20-50). All patients were categorized as Child-Pugh class A of chronic liver disease.

All cases were positive for HCV-RNA with a viral load ranged from low (<200 000 genome/ml) to high (500 000-

1000 000 genome/ml). No significant difference was found in viraemia among grades of hepatitis activity (p>0.05).

AST, ALT, as well as bilirubin levels were steadily elevated along grades of hepatitis activity (Table 1).

Table 2 showed that most cases were in METAVIR grades A1 and A2 of hepatitis activity (47.2% and 36.1% respectively) and F0/F1 METAVIR stage of fibrosis (61.2%).

Schistosomiasis was diagnosed as co-infection with CHC in 33.3% of the examined cases (24/72). Associated schistosomal affection was diagnosed upon presence of hepatic schistosomal granulomatous lesion or serological positivity for anti-schistosomal antibodies  $\pm$  circulating schistosomal antigen. All cirrhotic cases (6 cases) were found to be associated with schistosomiasis (Table 2, Fig.1).

Steatosis was present in 41.7% of examined cases (30/72) (Table 2), without significant difference between male and female cases. Steatosis correlated significantly with grades of hepatitis activity (r=0.446, p<0.001), stages of fibrosis (r= 0.256, p<0.05), bilirubin (r=0.541, p<0.001) and ALT levels (r=0.290, p<0.001).

In control hepatic tissue, the mean immunoexpression value of iNOS was  $17.5\pm4.63$  appeared as faint cytoplasmic staining localized in periportal hepatocytes (zone 1) with a sharp transition between iNOS-rich and iNOS-poor regions of the acinus. Endothelial NOS was expressed as widespread cytoplasmic staining in hepatocytes, sinusoidal and vascular endothelium (throughout all zones) with a mean value of  $56.25\pm20.48$  (Table 3).

In CHC, extent of iNOS expression was expanded to involve zones 2 and 3 of hepatic acini, inflammatory cells and endothelial lining of bile ducts and sinusoids with a mean value of  $43.19 \pm 18.21$ . The immunoexpression of iNOS was significantly up-regulated in higher grades of activity (p<0.05) compared to either lower grades or controls (Table 3). Liver biopsies of F0/F1 and F2 patients revealed a discrete and isolated iNOS positive immunoreactions in the cytoplasm of hepatocytes, mainly surrounding areas of portal fibrosis (Fig.2A).while in advanced stages of liver fibrosis and cirrhotic patients (F4), there was a uniform distribution of iNOS in the hepatocytes of cirrhotic regions with a significant increase of iNOS immnoexpression compared to other stages(p<0.05) (Table4&Fig.2B). No difference was found in iNOS expression in liver biopsies with or without hepatic schistosomal infection (Table 5).

The pattern of eNOS immunoreactivity in CHC patients was similar to that of iNOS with additional translocation to hepatocytic nuclei. Extent of tissue expression of eNOS showed significant down-regulation in A3 grade compared to other ones as well as over-expression in F4stage compared to other stages (Tables3&4). In addition, it was found that eNOS was significantly over-expressed in cases associated with schistosomal infection compared to negative ones (p<0.01) (Table 5; Fig.3).

Measurement of serum nitrite/nitrate levels (serum NO) showed a significant increase in CHC patients group (8.86±7.42) compared to controls (6.95±0.33) (Tables 3,4) without significant difference between schistosomal and non schistosomal patients (Table 5). Serum NO level significantly correlated to hepatitis activity, fibrotic stage, steatosis extent, and serum bilirubin level (Table 6).

Statistical evaluation of data showed that extent of iNOS expression correlated significantly with hepatic activity, fibrosis, steatosis extent, bilirubin, ALT and nitrite/nitrate levels (Table 6).

Spearmen correlation test proved that eNOS extent of expression inversely correlated with upgrading of hepatitis activity (r=-0.301, p<0.01) and positively correlated with presence of schistosomal affection (r=0.253, p<0.01) (Table 6).

# Discussion

Nitric oxide (NO), an important nitrogen reactive species, is a free radical with controversial roles which can be

		METAVIR grades of activity				
Items	Normal value	A1	A2	A3		
		Mean ± SD	Mean ± SD	Mean ± SD		
AST (IU/L)	≤12	41.82±26.46	59.30±34.48	93.0±61.3*#		
ALT (IU/L)	≤12	49.52±41.92	65.30±33.41	117.0±97.59*#		
Bilirubin (mg/dL)	0-1	0.68±0.23	0.9±0.32	1.23±0.36*#		

Table 1: Serological parameters in different grades of hepatitis activity.

\* p<0.01 versus grade A2 activity.

<sup>#</sup>p<0.001 versus grade A1 activity.

AST: Asparate aminotransferase, ALT: Alanine aminotransferase

SD: Standard Deviation

	METAVIR grades of activity				
ItemsN of cases (%)	A1	A2	A3 N (%)		
	N (%)	N (%)			
Schistosomiasis					
Positive cases, N: 24 (33.3%)	16 (47.1)	6 (23.1)	2 (16.7)		
Negative cases, N: 48 (66.7%)	18 (52.9)	20 (76.9)	10 (83.3)		
Steatosis					
Positive cases, N: 30 (41.7%)	6 (17.6)	16 (61.5)	8 (66.7)		
Negative cases, N: 42 (58.3%)	28 (82.4)	10 (35.5)	4 (33.3)		
METAVIR stages of fibrosis					
F0/ F1 N: 44 (61.2%)	30 (68.2)	12 (27.3)	2 (4.5)		
F2 N: 14 (19.4%)	4 (28.6)	8 (57.1)	2 (14.3)		
F3 N: 8 (11.1%)	-	3 (37.5)	5 (62.5)		
F4 N: 6 (8.3%)	-	3 (50.0)	3 (50.0)		
Total N of cases: 72 (100%)	34 (47.2)	26 (36.1)	12 (16.7)		

#### Table 2: Incidence of schistosomiasis, steatosis, and fibrosis in different grades of hepatitis activity

Table 3: Immunoexpressions of iNOS and eNOS ,and serum level of nitrite/nitrate in different grades of hepatitis activity

	Control	CHC (N=72)	METAVIR grades of activity			
Items	(N=5)		A1 (N=34)	A2 (N=26)	A3 (N=12)	
	Mean ± SD	Mean ± SD	Mean ± SD	Mean ± SD	Mean ± SD	
iNOS eNOS	17.5±4.63 56.25±20.48	43.19±18.21 <sup>*</sup> 58.53 ±18.91	33.17±15.18 <sup>*</sup> 64.41±21.80	50.15±13.59*# 57.69±15.95	65.5±11.65 <sup>*#</sup> 50.83±14.89 <sup>#</sup>	
Nitrite/ nitrate	6.95±0.33	8.86±7.42*	6.91±7.62	8.21±4.49	15.82±8.36*#	

p < 0.05 compared to control.<sup>#</sup> p < 0.05 compared to other grades

iNOS: indicible nitric oxide synthase; eNOS: endothelial nitric oxide synthase.

SD: Standard Deviation; CHC: chronic hepatitis C

#### Table 4: Immunoexpressions of iNOS and eNOS, and serum level of nitrite/nitrate in different stages of hepatic fibrosis

	Control	СНС	METAVIR stages of fibrosis			
Items (N=5)		(N=72)	F0/F1 (N=44)	F2 (N=14)	F3 (N=8)	F4 (N=6)
	Mean ±SD	Mean ± SD	Mean±SD	Mean±SD	Mean±SD	Mean±SD
iNOS eNOS Nitrite/nitrate	17.5±4.63 56.25±20.48 6.95±0.33	43.19±18.21* 58.53 ±18.91 8.86±7.42	35.20±14.20* 60.65±20.56 5.82±5.13 <sup>#</sup>	57.14±12.09*△ 50.71±14.26△ 9.94±3.74 <sup>*</sup>	58.33±16.93*△ 56.67±13.66 12.18±6.23 <sup>*</sup>	80.1±0.20*# 70.2±0.30# 20.45±10.86 <sup>*</sup> °

p<0.01 compared to control. p<0.05 compared to other stages.

 $^{\circ}p$ <0.05 compared to F2 stage.  $^{\wedge}p$ <0.05 compared to F0/F1 stage

iNOS: indicible nitric oxide synthase; eNOS: endothelial nitric oxide synthase.

SD: Standard Deviation; CHC: chronic hepatitis C

Table 5: Immunoexpressions of iNOS and eNOS, and serum level of nitrite/nitrate in relation to schistosomiasis

Schistosomiasis	iNOS	eNOS	Nitrite/nitrate
	Mean ± SD	Mean ± SD	Mean ± SD
Positive (N=24) Negative (N= 48)	40.58±21.21 46.25±16.77	66.67±14.50* 56.25±20.49	8.53±8.49 9.03±6.92

\* p < 0.01 compared to negative group.

iNOS: indicible nitric oxide synthase; eNOS: endothelial nitric oxide synthase.

#### Table 6: Statistical correlation for studied parameters.

Studied parameters	Correlation co efficient (r)	p value
iNOS immunoexpression VS grades of hepatitis activity	0. 648	p<0.001
iNOS immunoexpression VS stages of hepatic fibrosis.	0.625	p<0.001
iNOS immunoexpression VS steatosis.	0.337	p<0.01
iNOS immunoexpression VS bilirubin level.	0.405	p<0.01
iNOSimmunoexpression VS ALT level.	0.294	p<0.001
iNOS immunoexpression VS nitrite/nitrate level.	0.755	p<0.001
eNOS immunoexpression VS grades of hepatitis activity	-0.301	p<0.01
eNOS immunoexpression VS Schistosomal affection.	0.253	p<0.01
Nitrite/nitrate level VS grades of hepatitis activity.	0.484	, p<0.001
Nitrite/nitrate level VS stages of hepatic fibrosis.	0.596	p<0.001
Nitrite/nitrate level VS extent of steatosis.	0.300	p<0.05
Nitrite/nitrate level VS bilirubin level	0.306	p<0.01

VS = versus.

iNOS: indicible nitric oxide synthase; eNOS: endothelial nitric oxide synthase.

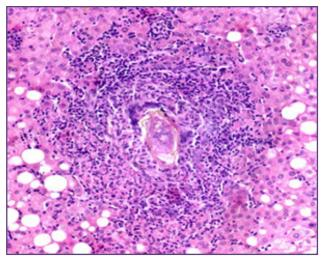

Fig. 1: Granulomatous lesion developed encircling schistosomal ova in a case of HCV infected liver with evident steatosis (Hx and Eosin stain X400).

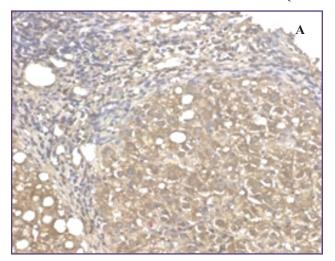

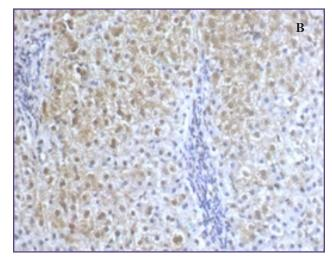

Fig. 2: Immunohistochemistry for iNOS in liver sections expressed as brown cytoplasmic staining in hepatocytes, (A) a case of CHC with mild activity and fibrosis (A1F0/F1) showing zonal distribution of staining mainly periportal; (B) wide marked iNOS expression in hepatocytes and portal inflammatory cells in a cirrhotic liver on top of CHC. iNOS: inducible nitric oxide synthase; CHC: chronic hepatitis C (X400).

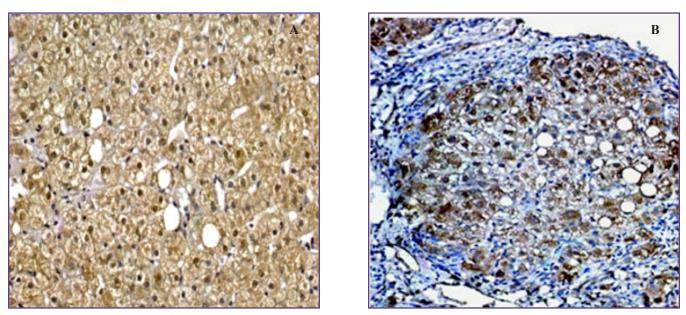

Fig. 3: Immunohistochemistry for eNOS in liver sections expressed as brown cytoplasmic and additional nuclear staining in hepatocytes (A) wide cytoplasmic expression of eNOS in hepatocytes in a case of CHC with mild activity and fibrosis (A1F0/F1). (B) Marked cytoplasmic expression of eNOS in regenerating nodule of cirrhotic liver as well as in endothelium of portal vasculature (X400).

generated in almost all hepatic cells (hepatocytes, kupffer, endothelial and hepatic stellate cells).<sup>[8]</sup>NO is an important mediator of liver physiology and pathophysiology.<sup>[29]</sup>It is conceivable that, in the intra-hepatic microenvironment of CHC, an important source of NO exists. Since a marked induction of iNOS expression is observed in the majority of hepatocytes from patients with CHC, it is likely that these liver cells are a powerful cellular source of large quantities of NO.<sup>[30]</sup>

In CHC, it has been suggested that the viral infection itself, by mechanisms not yet fully understood, may be a triggering factor. It could be suggested that this nitration process represents a non-specific pathogenic mechanism, common to different chronic inflammatory diseases and secondary to the elicitation of inflammation rather than its cause.<sup>[15]</sup> Machida et al. concluded that HCV infection can stimulate production of NO through activation of the gene for iNOS by the viral core.<sup>[31]</sup>

Hepatitis C virus infection induces the production of total nitric oxide (NO), i.e.,  $NO_x$  which includes both nitrites  $(NO_3^{-1})$  and nitrates  $(NO_3^{-1})$ .<sup>[31]</sup>

Serum NO level in CHC patient was studied through estimation of nitrate or nitrite/nitrate level in multiple researches. In chronic active hepatitis patients, Parvu et al did not found difference in nitrite/nitrate levels of the patients and healthy control,<sup>[32]</sup>multiple studies recorded increased nitric oxide serum level in advanced stages of cirrhosis (Child class B&C),<sup>[23, 33-35]</sup>while McNaughton et al were unable to detect significant changes in serum NO of their patients with viral hepatitis, cirrhosis, and cholestasis when compared with controls.<sup>[36]</sup>In our study, serum nitrite/nitrate level variably increased in diseased cases with definite correlation to grade of hepatitis activity, stage of fibrosis, and extent of tissue expression of iNOS. No significant difference was recorded in NO serum level or hepatic expression of iNOS between our schistosomal and non schistosomal patients. Although Hassan et al estimated enhanced NO levels in cirrhotic patients with HCV infection and schistosomiasis compared to nonschistosomal HCV infected patients.<sup>[23]</sup>

We found that iNOS was constitutively expressed in a zonal pattern in the normal hepatic acinus. The distribution of iNOS showed the strongest expression in the periportal region, with diminution of intensity toward the perivenous regions of the hepatic acinus. These results agree with those of McNaughton et al.<sup>[36]</sup>Our study also provides the evidence that there was increased production of NO in CHC patients, appeared as over-expression of iNOS with an almost diffuse distribution pattern throughout the hepatic lobules mainly in hepatocytic cytoplasm but also in nuclei. These results were in contention with several studies conducted before.<sup>[8,10,11,15,18]</sup>Furthermore iNOS consistently labeled mononuclear cells infiltrating portal tracts in all our hepatitis samples. Also,this over-expression of iNOS correlated with disease severity in the form of hepatitis

activity and fibrosis which is consistent with the results of Atik et al.<sup>[15]</sup>

In this study, eNOS immunostaining was uniformly distributed in hepatocytes, present in the endothelium of hepatic arteries, terminal hepatic venules and sinusoids. Interestingly, the epithelium of biliary ducts showed strong expression of eNOS. Thus, in addition to endothelial cells, both hepatocytes and biliary epithelium express eNOS. There are very few studies that have examined the role of NO in biliary epithelial cell function. The functional significance of eNOS expression in the endothelium as a regulator of blood flow and cell–cell interactions has been proposed.<sup>[36]</sup>

The immunohistochemical analysis in our study showed profound changes in the cellular distribution of eNOS in CHC tissue samples, leading to its translocation to hepatocytic nuclei. Interestingly, growth factors such as vascular-endothelial growth factor are known to cause nuclear translocation of eNOS in vascular endothelium. <sup>[37]</sup>The significance of this observation is unclear. Again, nuclear translocation of eNOS may merely reflect "growth factor storm" that is characteristic of chronic liver inflammation and cirrhosis.<sup>[38]</sup>Alternatively, the eNOS translocation may be a part of a liver defense mechanism aimed at limiting the effects of growth factors by decreasing the rate of cellular proliferation or apoptosis that is known to be regulated by NO.<sup>[36]</sup>

Schistosomiasis is an intravascular disease associated with inflammation, fibrosis and venous intrahepatic portal lesions which are the main pathogenic factors in production of portal hypertension leading to perisinusoidal block and increased resistance to portal blood flow.<sup>[39]</sup> Increased NO metabolism is associated with the hemodynamic alteration induced by portal hypertension,<sup>[33, 35]</sup> as endothelial cells control vascular tonus and permeability <sup>[21]</sup> via NO generation by eNOS.<sup>[13]</sup> Chang et al suggested that eNOS rather than iNOS involved in vascular response to vasoconstrictors in portal-systemic collaterals of portal hypertension.<sup>[22]</sup>This may explain the significant over-expression of eNOS in our cases associated with Schistosomal affection compared to negative ones.

### Conclusion

Both iNOS and eNOS proteins are differentially expressed in healthy human liver, and this expression is altered in chronic hepatitis C with or without schistosomiasis. Similarly, serum nitrite/nitrate level is elevated in these disease entities. Schistosomal coinfection can be considered as a risk factor for haemodynamic disturbance in CHC patients. So, our findings triggered us to hypothesize the possible use of NO markers as an independent predictor of virological response in HCV genotype 4 infected patients. Further studies are required to determine whether iNOS inhibitors could be useful in reducing liver disease severity and improve the benefits of antiviral therapies.

### Abbreviations

World Health Organization, WHO; hepatitis C virus, HCV; nitric oxide, NO; nitric oxide synthase, NOS; endothelial NOS, eNOS; inducible NOS, iNOS; chronic hepatitis C, CHC; Asparate aminotransferase, AST; Alanine aminotransferase, ALT; enzyme-linked immunosorbent assay, ELISA.

# Funding

This work was financed by TBRI internal project No78T. Principal investigator: Prof. Dr. Afkar A. Badawy.

# **Competing Interests**

None Declared

# References

- World Health Organization (WHO). Hepatitis C Fact Sheet. http://www.who.int/mediacentre/factsheets/ fs164/en/[updated July 2015].
- Mohamoud YA, Mumtaz GR, Rimo S, Miller D, Abu Raddad LJ. The epidemiology of hepatitis C in Egypt: a systemic review and data synthesis. Infect Dis 2013; 24(13):288-309.
- Ibrahim M, Gomaa W, Ibrahim Y, El Hadad H, Shatat M, Abdel Aleem A, et al. Nitric oxide levels and sustained virological response to pegylated-interferon alpha2a plus ribavirin in chronic HCV genotype 4 hepatitis: a prospective study. J Gastrointesin LiverDis 2010; 19(4):387-392.
- 4. Barakat SMR. Epidemiology of Schistosomiasis in Egypt: Travel through time:review. J Advanced Research 2013; 4(5):425-432.
- 5. World Health Organization (WHO). Schistosomiasis. http://www.who.int/schistosomiasis/en/. Accessed2011; 23 Feb 2012.
- Strickland GT. Liver disease in Egypt: hepatitis C superseded schistosomiasis as a result of iatrogenic and biological factors. Hepatol. 2006; 34(5):915-937.
- Diesen DL, Kuo PC.Nitric oxide and redox regulation in the liver: Part I. General considerations and redox biology in hepatitis. J SurgRes 2010;162(1): 95-109
- 8. Tache DE, Stanciulescu CE, Banit IM, Purcaru SO, Andrei AM, Comanescu V,et al. Inducible nitric oxide synthase expression (iNOS) in chronic viral

hepatitis and its correlation with liver fibrosis. Rom J MorpholEmbryol 2014; 55(2):539-543.

- 9. Antonescu A, Muresan M, Micle O, Dobjanschi L, Vicas L, Dorofteiu M. Serum oxidative stress parameters and homocysteine levels in patients with renal transplant.Farmacia.LVI 2008; (3):352-358.
- 10. Vince AR, Hayes MA, Jefferson BJ, Stalker MJ. Hepatic injury correlates with apoptosis, regeneration, and nitric oxide synthase expression in canine chronic liver disease. Veterinary Pathology 2013; 51(5):932-945.
- Mohammed NA, Abd El-Aleem S, Appleton I, Maklouf MM, Said M, McMahon RF. Expression of nitric oxide synthase isoforms in human liver cirrhosis. J Pathol 2003; 200 (5): 647-655.
- Kim HS, Jung YY, Do SI. Hepatic inducible nitric oxide synthase expression increases upon exposure to hypergravity. Braz J Med Biol Res 2014; 47(11):940-946.
- Parola M, Robino G. Oxidative stress –related molecules and liver fibrosis. J Hepatol 2001; 35(2):297-306.
- Ahn B, Han BS, Kim DJ, Ohshima H. Immunohistochemical localization of inducible nitric oxide synthase and 3-nitrotyrosine in rat liver tumors induced by N-nitrosodiethylamine. Carcinogenesis 1999; 20:1337-1344.
- 15. Atik E, Onlen Y, Savas L, Doran F. Inducible nitric oxide synthase and histopathological correlation in chronic viral hepatitis. Int J Infect Dis 2008; 12(1):12-15.
- 16. Kim PK, Zamora R, Petrosko P, Billiar TR. The regulatory role of nitric oxide in apoptosis. IntImmunopharmacol 2001; 1(8): 1421-1441.
- Hon WM, Lee KH, Khoo HE. Nitric oxide in liver diseases: friend, foe, or just passerby? Ann NY AcadSci 2002; 962: 275-95.
- Wu J, Wang K, Han LY, Fan YC. Increased expression of inducible nitric oxide synthase in chronic hepatitis B patients is correlated with histopathological grading and staging. Zhonghua Shi Yan He Lin Chuang Bing Du XueZaZhi2008;22(1):57-59.
- 19. Leung TM, Fung ML, Liong EC, Lau TYH, Nanji AA, Tipoe GL. Role of nitric oxide in the regulation of fibrogenic factors in experimental fibrosis in mice. HistolHistopathol 2011;26:201-211.
- Hu LS, George J, WangJH. Current concepts on the role of nitric oxide in portal hypertension. World J Gastroenterol2013;19(11):1707-1717.

- Maruyama H, Yokosuka O. Pathophysiology of portal hypertension and esophageal varices. International J Hepatol2012;Article ID 895787,7 pages.
- 22. Chang CC, Huang HC, Wang SS, Lee FY, Chang FY, Lin HC, et al. Involvement of constitutive nitric oxide synthase in the portal-systemic collaterals of portal hypertensive rats.J Chinese Medical Association 2005;68(6):245-249.
- 23. Hassan MI, Kassim SK, Ali HS, Sayed El-DA, Khalifa A. Evaluation of nitric oxide (NO) levels in hepatitis C virus (HCV) infection: relationship to schistosomiasis and liver cirrhosis among Egyptian patients. Dis Markers 2002; 18(3): 137-42.
- 24. Reitaman, S. and Frankel, S. A colourimetric method for the determination of serum glutamic oxaloacetic and glutamic pyruvic transaminases. Am J ClinPathol1957; 28: 56-63.
- 25. Demerdash ZA, Mohamed SH, Shaker ZA, Hassan SI, El Attar GM, Saad-El Din A, et al. Detection of circulating schistosoma antigens in serum and urine of Schistosomiasis patients and assessment of cure by a monoclonal antibody. J Egypt SocParasitol 1995; 25:471-484.
- 26. Engvall E, Perlman P. Enzyme linked immunosorbent assay (ELISA). Quantitative assay of immunoglobulin G. J Immunochem 1971;8: 871-874.
- 27. Saber MA, Omar M, Badawi H. Comparative studies in serological diagnosis of hepatitis C virus(HCV) infection. J HepGastInf Dis1995; 3: 47-51.
- Brunt EM. Grading and staging the histopathological lesions of chronic hepatitis: The knodell histologic activity index and beyond. Hepatology 2000; 13(1): 241-246.
- Iwakiri Y, Kim MY. Nitric oxide in liver diseases. Trends in Pharmacological sciences 2015;36(8):524-536.
- Sanz-Cameno P, Medina J, Garcia-Buey L, Garcia-Sanchez A, Borque MJ, Martin-Vilchez S, et al. Enhanced intrahepatic inducible nitric oxide synthase expression and nitrotyrosine accumulation in primary biliary cirrhosis and autoimmune hepatitis. J Hepatol 2002; 37: 723-9.
- 31. Machida k, Cheng k, Sung V, Lee kj, Levine A, Lai M. Hepatitis C virus infection activates the immunologic (Type II) isoform of nitric oxide synthase and thereby enhances DNA damage and mutations of cellular genes. J Virol 2004; 78: 8835–8843.
- 32. Parvu AE, Negrean V, Manea LP, Cosma A, Draghici A, Uifalean A, et al.Nitric oxide in patients with

chronic liver diseases. Romannian J Gastroenterol 2005;14(3):225-230.

- 33. Arkenau HT, Stichtenoth DO, Frolich JC, Manns MP, Boker KH. Elevated nitric oxide levels in patients with chronic liverdisease and cirrhosis correlate with disease stage and parameters of hyperdynamic circulation.Z Gastroenterol.2002; 40(11):907-920.
- El-Sherif AM, Abou-Shady MA, Al-Bahrawy AM, Bakr RM, Hosny AM.Nitric oxide levels in chronic liver disease patients with and withoutoesophagealvarices. HepatolInt 2008;2:341-345.
- Deshmukh A, More UK, Tilak MA, Sontakke AN, Deshmukh UD. Role of Nitric Oxide in liver cirrhosis. Indian J of basic and applied medical res 2013; 2(6):546-550.

- McNaughton L, Puttagunta L, Martinez-Cuesta M, Kneteman N, Mayers I, Moqbel R, et al. Distribution of nitric oxide synthase in normal and cirrhotic human liver. ProcNatlAcadSci2002; 99:17161-6.
- 37. Feng Y, Venema VJ, Venema RC, Tsai N, Caldwell RB.VEGF induces nuclear translocation of Flk-1/ KDR, endothelial nitric oxide synthase, and caveolin-1 in vascular endothelial cells. BiochemBiophys Res Commun 1999; 256: 192-197.
- Harada K, Shiota G, Kawasaki H. Transforming growth factor-alpha and epidermal growth factor receptor in chronic liver disease and hepatocellular carcinoma. Liver 1999;19: 318-325.
- Oliveira SDS, Silva RC, Silva CLM. Endothelial P2X7 receptors' expression is reduced by schistosomiasis. Purinergic Signaling.2013; 9:81-89.